

ESSENTIALS of Maternity, Newborn, & Women's Health Nursing - THIRD EDITION

Susan Scott Ricci, ARNP, MSN, MEd

3: Anatomy and Physiology of the Reproductive System

Learning Objectives

Upon completion of the chapter, you will be able to:

- **1.** Define the key terms used in this chapter.
- **2.** Contrast the structure and function of the major external and internal female genital organs.
- **3.** Outline the phases of the menstrual cycle, the dominant hormones involved, and the changes taking place in each phase.
- **4.** Classify external and internal male reproductive structures and the function of each in hormonal regulation.

KEY TERMS

breasts

cervix

endometrium

estrogen

fallopian tubes

follicle-stimulating hormone (FSH)

luteinizing hormone (LH)

menarche

menstruation

ovaries

ovulation

penis

progesterone

testes

uterus

vagina

vulva

ESSENTIALS of Maternity, Newborn, & Women's Health

Nursing - THIRD EDITION

Susan Scott Ricci, ARNP, MSN, MEd

The reproductive system consists of organs that function in the production of offspring. The female reproductive system produces the female reproductive cells (the eggs, or ova) and contains an organ (uterus) in which development of the fetus takes place; the male reproductive system produces the male reproductive cells (the sperm) and contains an organ (penis) that deposits the sperm within the female. Nurses need to have a thorough understanding of the anatomy and physiology of the male and female reproductive systems to be able to assess the health of these systems, to promote reproductive system health, to care for conditions that might affect the reproductive organs, and to provide client teaching concerning the reproductive system. This chapter reviews the female and male reproductive systems and the menstrual cycle as it relates to reproduction.

FEMALE REPRODUCTIVE ANATOMY AND PHYSIOLOGY

The female reproductive system is composed of both external and internal reproductive organs.

External Female Reproductive Organs

The external female reproductive organs collectively are called the **vulva** (which means “covering” in Latin). The vulva serves to protect the urethral and vaginal openings and is highly sensitive to touch to increase the female's pleasure during sexual arousal (Stables & Rankin, 2010). The structures that make

ESSENTIALS of Maternity, Newborn, & Women's Health Nursing - THIRD EDITION

Susan Scott Ricci, ARNP, MSN, MEd

up the vulva include the mons pubis, the labia majora and minora, the clitoris and prepuce, the structures within the vestibule, and the perineum ([Fig. 3.1](#)).

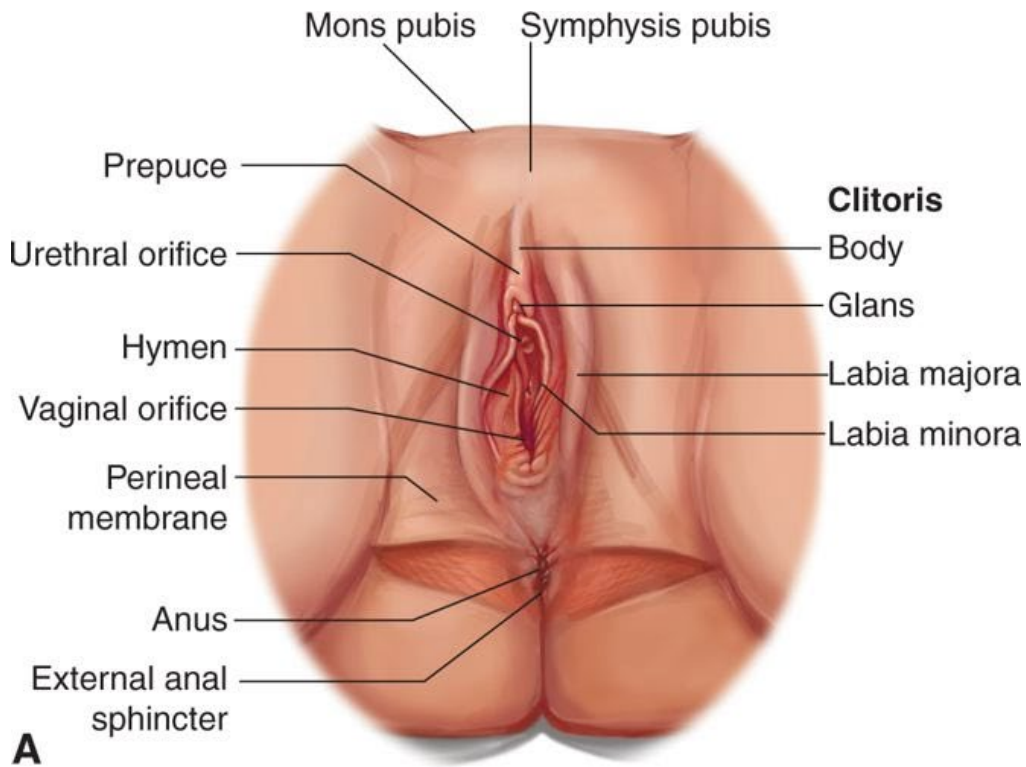

FIGURE 3.1

(A) The external female reproductive organs. (B) Normal appearance of external structures. (Photo by B. Proud.)

Mons Pubis

The mons pubis is the elevated, rounded fleshy prominence over the symphysis pubis. The skin of this fatty tissue is covered with public hair after puberty. The mons pubis protects the symphysis pubis during sexual intercourse.

Labia

The labia majora (large lips), which are relatively large and fleshy, are comparable to the scrotum in males. The labia majora contain sweat and sebaceous (oil-secreting) glands; after puberty, they are covered with hair. Their function is to protect the vaginal opening. The labia minora (small lips) are the delicate hairless inner folds of skin; they can be very small or up to 2 inches wide. They lie just inside the labia majora and surround the openings to the vagina and urethra. The labia minora grow down from the anterior inner part of the labia majora on each side. They are highly vascular and abundant in nerve supply. They lubricate the vulva, swell in response to stimulation, and are highly sensitive.

Clitoris and Prepuce

The clitoris is a small, cylindrical mass of erectile tissue and nerves. It is located at the anterior junction of the labia minora. There are folds above and below the clitoris. The joining of the folds above the clitoris forms the prepuce, a hood-like covering over the clitoris; the junction below the clitoris forms the frenulum.

Take Note!

The hood-like covering over the clitoris is the site for female circumcision, which is still practiced in some countries by some cultures.

A rich supply of blood vessels gives the clitoris a pink color. Like the penis, the clitoris is very sensitive to touch, stimulation, and temperature and can become erect. For its small size, it has a generous blood and nerve supply. There are more free nerve endings of sensory reception located on the clitoris than on any other part of the body, and it is, unsurprisingly, the most erotically sensitive part of the genitalia for most females. Its function is sexual stimulation (Kandeel, 2010).

ESSENTIALS of Maternity, Newborn, & Women's Health Nursing - THIRD EDITION

Susan Scott Ricci, ARNP, MSN, MEd

Take Note!

The word clitoris is from the Greek word for “key”; in ancient times the clitoris was thought to be the key to a woman’s sexuality.

Vestibule

The vestibule is an oval area enclosed by the labia minora laterally. It is inside the labia minora and outside of the hymen and is perforated by six openings. Opening into the vestibule are the urethra from the urinary bladder, the vagina, and two sets of glands. The opening to the vagina is called the introitus, and the half-moon-shaped area behind the opening is called the fourchette. Through tiny ducts beside the introitus, Bartholin’s glands, when stimulated, secrete mucus that supplies lubrication for intercourse. Skene’s glands are located on either side of the opening to the urethra. They secrete a small amount of mucus to keep the opening moist and lubricated for the passage of urine (Patton, Thibodeau, & Douglas, 2012).

The vaginal opening is surrounded by the hymen (maidenhead). The hymen is a tough, elastic, perforated, mucosa-covered tissue across the vaginal introitus. In a virgin, the hymen may completely cover the opening, but it usually encircles the opening like a tight ring. Because the degree of tightness varies among women, the hymen may tear at the first attempt at intercourse, or it may be so soft and pliable that no tearing occurs. In a woman who is not a virgin, the hymen usually appears as small tags of tissue surrounding the vaginal opening, but the presence or absence of the hymen can neither confirm nor rule out sexual experience (Kandeel, 2010).

Take Note!

Heavy physical exertion, use of tampons, or injury to the area can alter the appearance of the hymen in girls and women who have not been sexually active.

Perineum

The perineum is the most posterior part of the external female reproductive organs. This external region is located between the vulva and the anus. It is made up of skin, muscle, and fascia. The perineum can become lacerated or incised during childbirth and may need to be repaired with sutures. Incising the

ESSENTIALS of Maternity, Newborn, & Women's Health

Nursing - **THIRD EDITION** Susan Scott Ricci, **ARNP, MSN, MEd**

perineum area to provide more space for the presenting part is called an episiotomy. Although still a common obstetric procedure, the use of episiotomy has decreased during the past 25 years. The procedure should be applied selectively rather than routinely. An episiotomy can add to postpartum discomfort and perineal trauma and can lead to fecal incontinence (Bick, 2011).

Internal Female Reproductive Organs

The internal female reproductive organs consist of the vagina, uterus, fallopian tubes, and ovaries ([Fig. 3.2](#)). These structures develop and function according to specific hormonal influences that affect fertility and childbearing.

ESSENTIALS of Maternity, Newborn, & Women's Health Nursing - THIRD EDITION

Susan Scott Ricci, ARNP, MSN, MEd

FIGURE 3.2



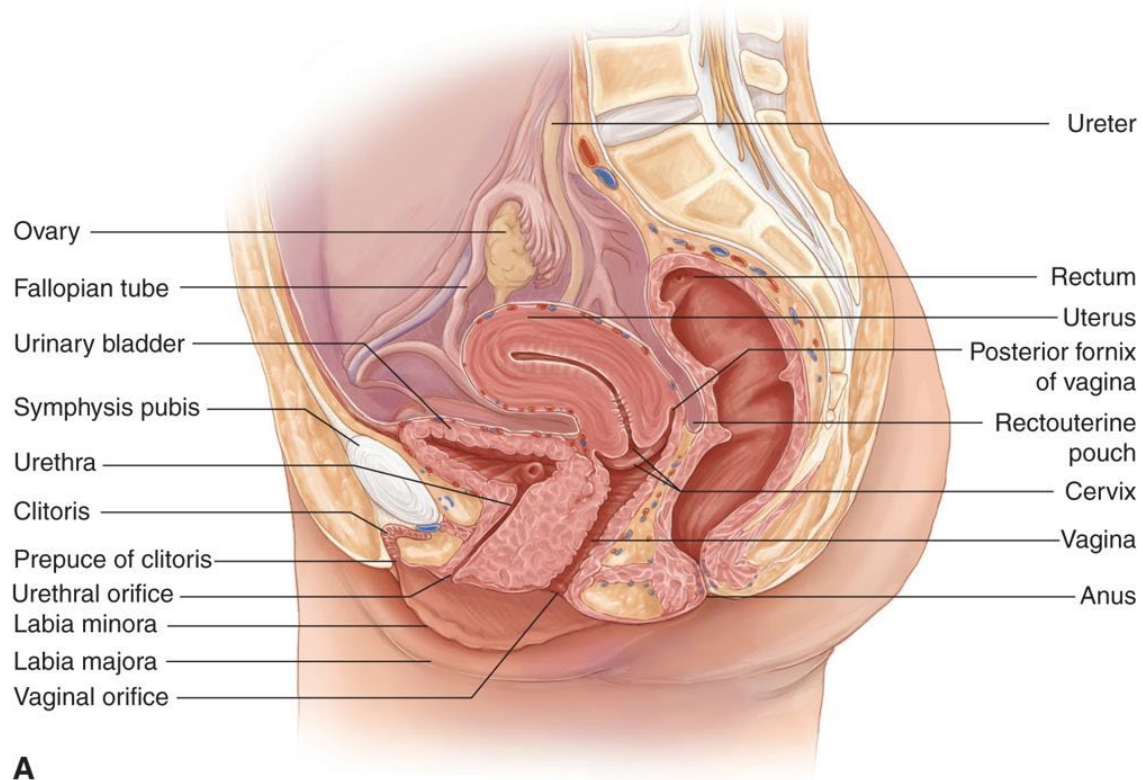

A



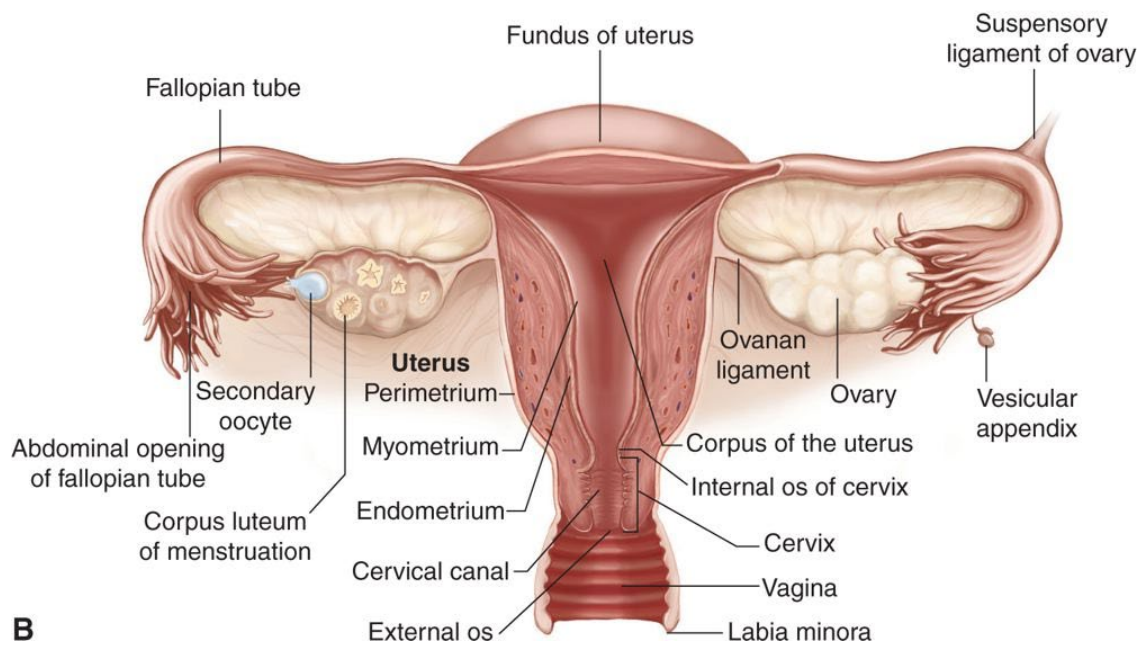

B

ESSENTIALS of Maternity, Newborn, & Women's Health

Nursing - **THIRD EDITION** Susan Scott Ricci, **ARNP, MSN, MEd**

The internal female reproductive organs. (A) Lateral view. (B) Anterior view. (Source: Anatomical Chart Company. [2001]. *Atlas of human anatomy*. Springhouse, PA: Springhouse.)

Vagina

The **vagina** is a highly distensible canal situated in front of the rectum and behind the bladder. It is a tubular, fibromuscular organ lined with mucous membrane that lies in a series of transverse folds called rugae. The rugae allow for extreme dilation of the canal during labor and birth. The vagina is a canal that connects the external genitals to the uterus. It receives the penis and the sperm ejaculated during sexual intercourse, and it serves as an exit passageway for menstrual blood and for the fetus during childbirth. The front and back walls normally touch each other so that there is no space in the vagina except when it is opened (e.g., during a pelvic examination or intercourse). In the adult, the vaginal cavity is 3 to 4 inches long. Muscles that control its diameter surround the lower third of the vagina. The upper two thirds of the vagina lies above these muscles and can be stretched easily. During a woman's reproductive years, the mucosal lining of the vagina has a corrugated appearance and is resistant to bacterial colonization. Before puberty and after menopause (if the woman is not taking estrogen), the mucosa is smooth due to lower levels of estrogen (Dorland, 2012).

The vagina has an acidic environment, which protects it against ascending infections. Antibiotic therapy, douching, perineal hygiene sprays, and deodorants upset the acid balance within the vaginal environment and can predispose women to infections.

Uterus

The **uterus** is a pear-shaped muscular organ at the top of the vagina. It lies behind the bladder and in front of the rectum and is anchored in position by eight ligaments, although it is not firmly attached or adherent to any part of the skeleton. A full bladder tilts the uterus backward; a distended rectum tilts it forward. The uterus alters its position by gravity or with change of posture, and is the size and shape of an inverted pear. It is the site of menstruation, implantation of a fertilized ovum, development of the fetus during pregnancy, and labor. Before the first pregnancy, it measures approximately 3 inches long, 2 inches wide, and 1 inch thick. After a pregnancy, the uterus remains larger than before the pregnancy. After menopause, it becomes smaller and atrophies.

The uterine wall is relatively thick and composed of three layers: the endometrium (innermost layer), the myometrium (muscular middle layer), and the perimetrium (outer serosal layer that covers the body of the uterus). The **endometrium** is the mucosal layer that lines the uterine cavity in nonpregnant women. It varies in thickness from 0.5 to 5 mm and has an abundant supply of glands and blood vessels (Stables & Rankin, 2010). The myometrium makes up the major portion of the uterus and is composed of smooth muscle linked by connective tissue with numerous elastic fibers. During pregnancy, the upper myometrium undergoes marked hypertrophy, but there is limited change in the cervical muscle content.

ESSENTIALS of Maternity, Newborn, & Women's Health

Nursing - **THIRD EDITION** Susan Scott Ricci, **ARNP, MSN, MEd**

Anatomic subdivisions of the uterus include the convex portion above the uterine tubes (the fundus); the central portion (the corpus or body) between the fundus and the cervix; and the cervix, or neck, which opens into the vagina.

CERVIX

The **cervix**, the lower part of the uterus, opens into the vagina and has a channel that allows sperm to enter the uterus and menstrual discharge to exit. It is composed of fibrous connective tissue. During a pelvic examination, the part of the cervix that protrudes into the upper end of the vagina can be visualized. Like the vagina, this part of the cervix is covered by mucosa, which is smooth, firm, and doughnut shaped, with a visible central opening called the external os (**Fig. 3.3**). Before childbirth, the external cervical os is a small, regular, oval opening. After childbirth, the opening is converted into a



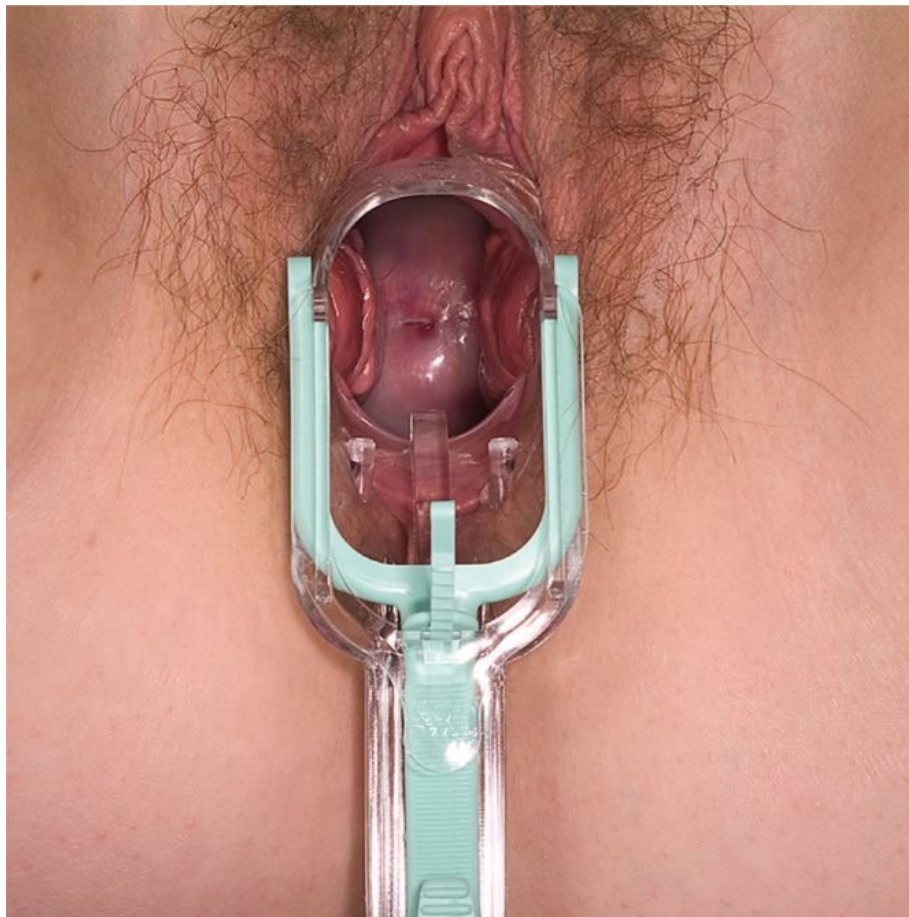

transverse slit that resembles lips (**Fig. 3.4**). Except during menstruation or ovulation, the cervix is usually a good barrier against bacteria. The cervix has an alkaline environment, which protects the sperm from the acidic environment in the vagina.

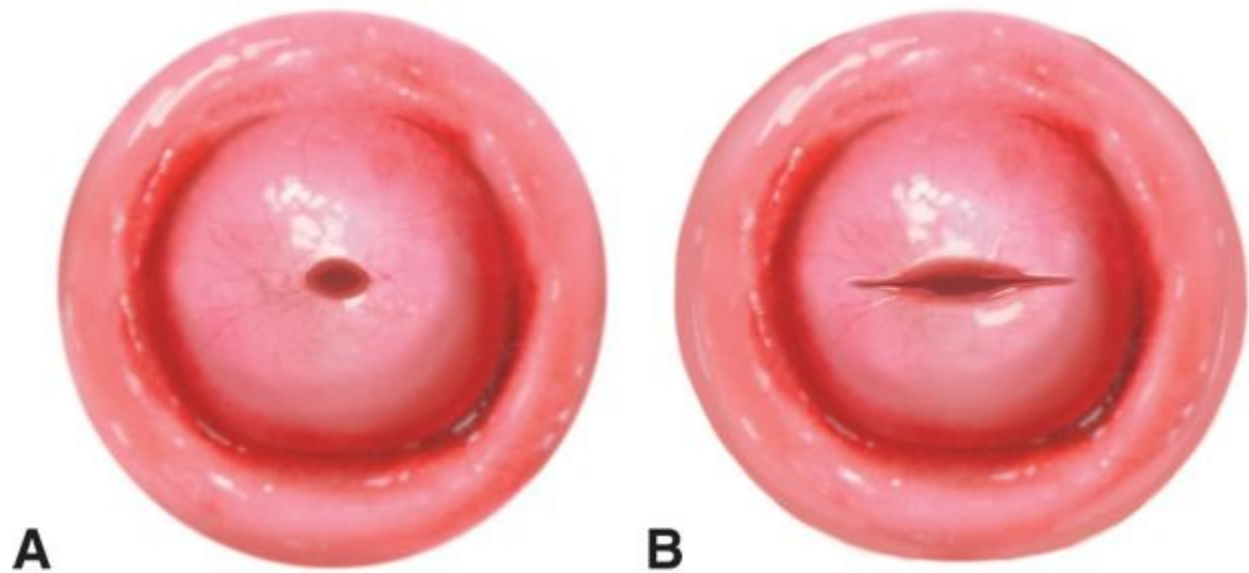

FIGURE 3.3

Appearance of normal cervix. *Note:* This is the cervix of a multipara female. (Photo by B. Proud.)

FIGURE 3.4

(A) Nulliparous cervical os. (B) Parous cervical os.

The canal or channel of the cervix is lined with mucus-secreting glands. This mucus is thick and impenetrable to sperm until just before the ovaries release an egg (**ovulation**). At ovulation, the consistency of the mucus changes so that sperm can swim through it, allowing fertilization. At the same time, the mucus-secreting glands of the cervix actually become able to store live sperm for 2 or 3 days. These sperm can later move up through the corpus and into the fallopian tubes to fertilize the egg; thus, intercourse 1 or 2 days before ovulation can lead to pregnancy. Because some women do not ovulate consistently, pregnancy can occur at varying times after the last menstrual period. The channel in the cervix is too narrow for the fetus to pass through during pregnancy, but during labor it stretches to let the newborn through.

CORPUS

The corpus, or the main body of the uterus, is a highly muscular organ that enlarges to hold the fetus during pregnancy. The inner lining of the corpus (endometrium) undergoes cyclic changes as a result of the changing levels of hormones secreted by the ovaries: it is thickest during the part of the menstrual cycle in which a fertilized egg would be expected to enter the uterus and is thinnest just after menstruation. If fertilization does not take place during this cycle, most of the

ESSENTIALS of Maternity, Newborn, & Women's Health

Nursing - **THIRD EDITION** Susan Scott Ricci, ARNP, MSN, MEd

endometrium is shed and bleeding occurs, resulting in the monthly period. If fertilization does take place, the embryo attaches to the wall of the uterus, where it becomes embedded in the endometrium (about 1 week after fertilization); this process is called implantation (Heffner & Schust, 2010). Menstruation then ceases during the 40 weeks (280 days) of pregnancy. During labor, the muscular walls of the corpus contract to push the baby through the cervix and into the vagina.

Fallopian Tubes

The **fallopian tubes** are hollow, cylindrical structures that extend 2 to 3 inches from the upper edges of the uterus toward the ovaries. Each tube is about 7 to 10 cm long (4 inches) and approximately 0.7 cm in diameter. The end of each tube flares into a funnel shape, providing a large opening for the egg to fall into when it is released from the ovary. Cilia (beating, hair-like extensions on cells) line the fallopian tube and the muscles in the tube's wall. The fallopian tubes convey the ovum from the ovary to the uterus and sperm from the uterus toward the ovary. This movement is accomplished via ciliary action and peristalsis. If sperm are present in the fallopian tube as a result of sexual intercourse or artificial insemination, fertilization of the ovum can occur in the distal portion of the tube. If the egg is fertilized, it will divide over a period of 4 days while it moves slowly down the fallopian tube and into the uterus.

Ovaries

The **ovaries** are a set of paired glands resembling unshelled almonds that are set in the pelvic cavity below and to either side of the umbilicus. They are usually pearl colored and oblong. They are homologous to the testes. Each ovary weighs from 2 to 5 g and is about 4 cm long, 2 cm wide, and 1 cm thick (Patton et al., 2012). The ovaries are not attached to the fallopian tubes but are suspended nearby from several ligaments, which help hold them in position. The development and the release of the ovum and the secretion of the hormones estrogen and progesterone are the two primary functions of the ovary. The ovaries link the reproductive system to the body's system of endocrine glands, as they produce the ova (eggs) and secrete, in cyclic fashion, the female sex hormones estrogen and progesterone. After an ovum matures, it passes into the fallopian tubes.

Breasts

The two mammary glands, or **breasts**, are accessory organs of the female reproductive system that are specialized to secrete milk following pregnancy. They overlie the pectoralis major muscles and extend from the second to the sixth ribs and from the sternum to the axilla. Each breast has a nipple located near the tip, which is surrounded by a circular area of pigmented skin called the areola. Each breast is composed of approximately 9 lobes (the number can range between 4 and 18), which contain glands (alveolar) and a duct (lactiferous) that leads to the nipple and opens to the outside ([Fig. 3.5](#)). The lobes are separated by dense connective and adipose tissues, which also help support the weight of the breasts (Patton et al., 2012).

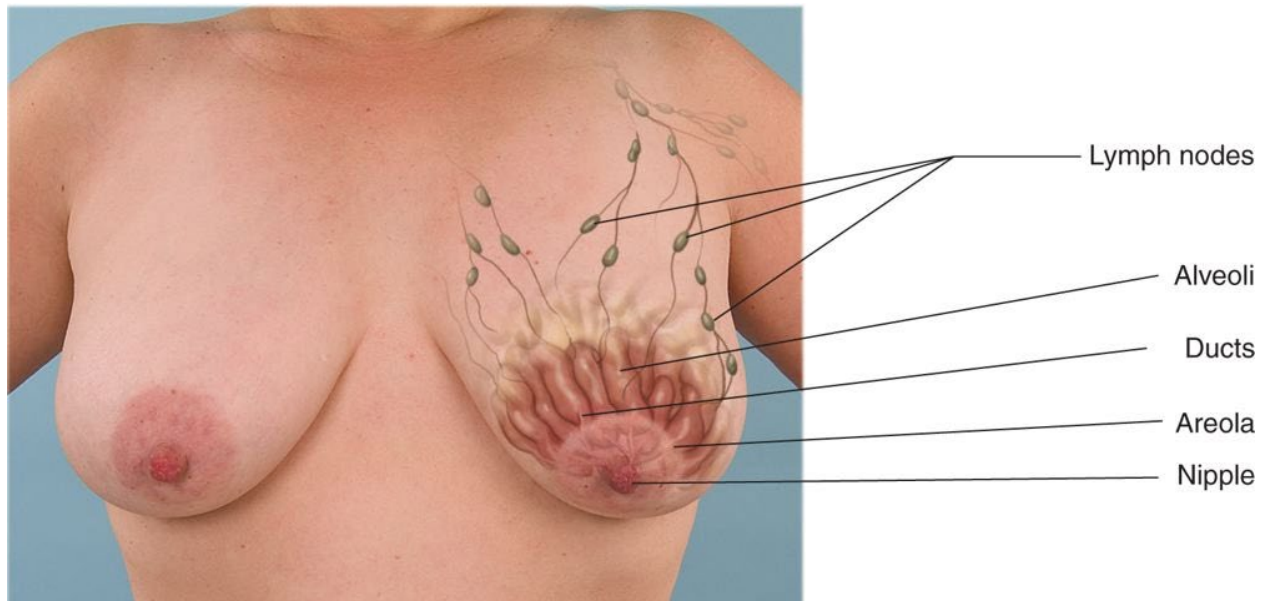

FIGURE 3.5

Anatomy of the breasts. (Photo by B. Proud.)

During pregnancy, placental estrogen and progesterone stimulate the development of the mammary glands. Because of this hormonal activity, the breasts may double in size during pregnancy. At the same time, glandular tissue replaces the adipose tissue of the breasts.

Following childbirth and the expulsion of the placenta, levels of placental hormones (progesterone and lactogen) fall rapidly, and the action of prolactin (milk-producing hormone) is no longer inhibited. Prolactin stimulates the production of milk within a few days after childbirth, but in the interim, dark yellow fluid called colostrum is secreted. Colostrum contains more minerals and protein, but less sugar and fat, than mature breast milk. Colostrum secretion may continue for approximately a week after childbirth, with gradual conversion to mature milk. Colostrum is rich in maternal antibodies, especially immunoglobulin A (IgA), which offers protection for the newborn against enteric pathogens.

Female Sexual Response

The sexual response starts in a state of sexual neutrality, and the person's sexual desire is more of a reciprocal response than a spontaneous one (Bia, 2011). When a female is sexually aroused, her brain coordinates a patterned sexual response cycle consisting of increased heart rate, respiratory rate, blood pressure, and general level of excitement (Golanty & Edlin, 2012). With sexual stimulation, tissues in the clitoris and breasts and around the vaginal orifice fill with blood and the erectile tissues swell. At the same time, the vagina begins to expand and elongate to

ESSENTIALS of Maternity, Newborn, & Women's Health

Nursing - THIRD EDITION Susan Scott Ricci, ARNP, MSN, MED

accommodate the penis. As part of the whole vasocongestive reaction, the labia majora and minor swell and darken. As sexual stimulation intensifies, the vestibular glands secrete mucus to moisten and lubricate the tissues to facilitate insertion of the penis.

Hormones play an integral role in the female sexual response as well. Adequate estrogen and testosterone must be available for the brain to sense incoming arousal stimuli. Research indicates that estrogen preserves the vascular function of female sex organs and affects genital sensation. It also is believed to promote blood flow to these areas during stimulation. Testosterone is needed to stimulate sexual desire in women (Hayes, 2011).

The zenith of intense stimulation is orgasm, the spasmodic and involuntary contractions of the muscles in the region of the vulva, the uterus, and the vagina that produce a pleasurable sensation to the woman. Typically the woman feels warm and relaxed after an orgasm. Within a short time after orgasm, the two physiologic mechanisms that created the sexual response, vasocongestion and muscle contraction, rapidly dissipate.

The orgasmic experience varies from person to person and from time to time in the same person. The myth that when a woman reaches orgasm, bells ring, the earth shakes, lights flash, and she moans and groans is just that—a myth. Some orgasms are intense, some are quiet, and some are gentle (Golanty & Edlin, 2012). At the completion of the sexual episode, the brain and body return to an unaroused state, which is termed *sexual resolution*.

THE FEMALE REPRODUCTIVE CYCLE

The female reproductive cycle is a complex process that encompasses an intricate series of chemical secretions and reactions to produce the ultimate potential for fertility and birth. The female reproductive cycle is a general term encompassing the ovarian cycle, the endometrial cycle, the hormonal changes that regulate them, and the cyclical changes in the breasts. The endometrium, ovaries, pituitary gland, and hypothalamus are all involved in the cyclic changes that help to prepare the body for fertilization. Absence of fertilization results in menstruation, the monthly shedding of the uterine lining. Menstruation (shedding of the endometrium) marks the beginning and end of the monthly cycle. Menopause is the naturally occurring cessation of regular menstrual cycles.

Menstruation

Menstruation is the normal, predictable physiologic process whereby the inner lining of the uterus (endometrium) is expelled by the body. Typically, this occurs monthly. Menstruation has many effects on girls and women, including emotional and self-image issues. In the United States, the average age at **menarche** (the start of menstruation in females) is 12.8 years, with a range between 8 and 18. Genetics is the most important factor in determining the age at which menarche starts, but geographic location, nutrition, weight, general health, nutrition, cultural and social practices, the girl's educational level, attitude, family environment, and beliefs are also important (Kumar & Srivastava, 2011). Pubertal events preceding the first menses have an orderly progression: thelarche, the development of breast buds; adrenarche, the appearance of

ESSENTIALS of Maternity, Newborn, & Women's Health

Nursing - **THIRD EDITION** Susan Scott Ricci, ARNP, MSN, MEd

pubic and then axillary hair, followed by a growth spurt; and menarche (occurring about 2 years after the start of breast development). In healthy pubertal girls, the menstrual period varies in flow heaviness and may remain irregular in occurrence for up to 2 years following menarche. After that time, the regular menstrual cycle should be established. Most women will experience 300 to 400 menstrual cycles within their lifetime (Carcio & Secor, 2010). Normal, regular menstrual cycles vary in frequency and blood loss (Kandeel, 2010). Irregular menses can be associated with irregular ovulation, polycystic ovary syndrome, weather conditions, stress, disease, and hormonal imbalances (Brown, Calibuso, & Roedl, 2011).

Think back to Linda, who was introduced at the beginning of the chapter. What questions might need to be asked to assess her condition? What laboratory work might be anticipated to validate her heavier flow?

Although menstruation is a normal process, various world cultures have taken a wide variety of attitudes toward it, seeing it as everything from a sacred time to an unclean time. Folk culture surrounding menstrual-related matters has considerable implications for symptom expression and treatment-seeking behavior. Recent research findings imply the need for education to help adolescent girls manage menstrual symptoms and increase awareness of the benefit of treating them. Given that menstrual-related information comes from mothers, family, and social culture, negative attitudes toward their monthly cycles can be formed in young impressionable girls. Nurses, through formal instruction, can help young girls in shaping good menstrual attitudes and a more positive image of this natural physiologic process. (Wong, 2011).

Take Note!

Knowledge about menstruation has increased significantly and attitudes have changed. What was once discussed only behind closed doors is discussed openly today.

Reproductive Cycle

The reproductive cycle, also referred to as the menstrual cycle, results from a functional hypothalamic–pituitary–ovarian axis and a precise sequencing of hormones that lead to ovulation. If conception does not occur, menses ensues. The ranges of normal menstrual cycles are as follows:

- Cycle length: 21 to 36 days
- Duration of flow: 3 to 7 days
- 1 to 2.5 ounces blood loss for each cycle (about 1 to 3 teaspoons)

The female reproductive cycle involves two cycles that occur simultaneously: the ovarian cycle, during which ovulation occurs, and the endometrial cycle, during which menstruation occurs. Ovulation divides these two cycles at midcycle. Ovulation occurs when the ovum is released from its follicle; after leaving the ovary, the ovum enters the fallopian tube and journeys toward

ESSENTIALS of Maternity, Newborn, & Women's Health Nursing - **THIRD EDITION** Susan Scott Ricci, **ARNP, MSN, MEd**

the uterus. If sperm fertilize the ovum during its journey, pregnancy occurs. **Figure 3.6** summarizes the menstrual cycle.

ESSENTIALS of Maternity, Newborn, & Women's Health Nursing - THIRD EDITION

Susan Scott Ricci, ARNP, MSN, MEd

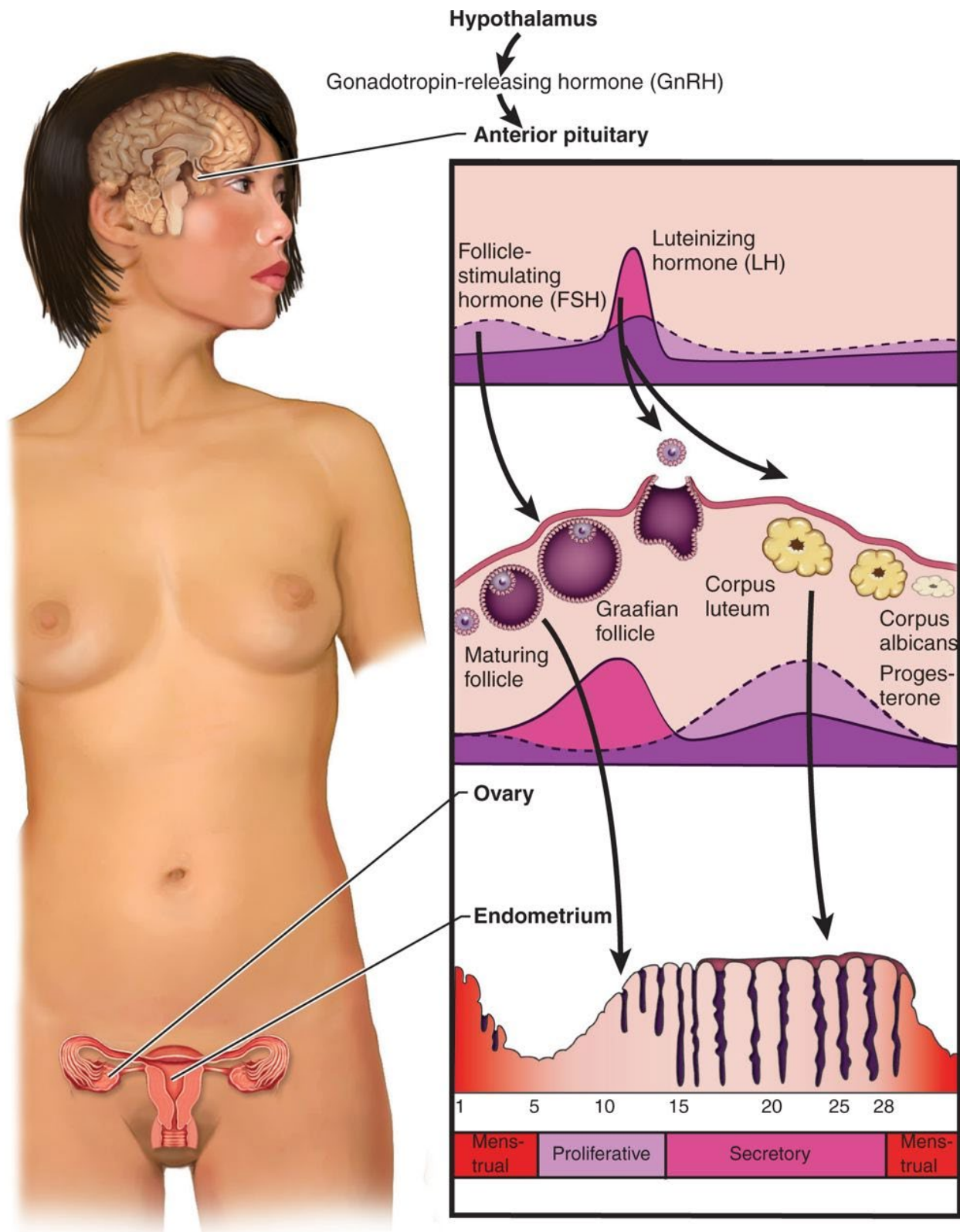

FIGURE 3.6

Menstrual cycle summary based on a 28-day (average) menstrual cycle.

Consider This

We had been married 2 years when my husband and I decided to start a family. I began thinking back to my high school biology class and tried to remember about ovulation and what to look for. I also used the Internet to find the answers I was seeking. As I was reading, it all started to come into place. During ovulation, a woman's cervical mucus increases and she experiences a wet sensation for several days midcycle. The mucus also becomes stretchable during this time. In addition, body temperature rises slightly and then falls if no conception takes place. Armed with this knowledge, I began to check my temperature daily before arising and began to monitor the consistency of my cervical mucus. I figured that monitoring these two signs of ovulation could help me discover the best time to conceive. After 6 months of trying without results, I wondered what I was doing wrong. Did I really understand my body's reproductive activity?

Thoughts: What additional suggestions might the nurse offer this woman in her journey to conception? What community resources might be available to assist this couple? How does knowledge of the reproductive system help nurses take care of couples who are trying to become pregnant?

Ovarian Cycle

The ovarian cycle is the series of events associated with a developing oocyte (ovum or egg) within the ovaries. Whereas men manufacture sperm daily, often into advanced age, women are born with a single lifetime supply of ova that are released from the ovaries gradually throughout the childbearing years. In the female ovary, 2 million oocytes are present at birth, and about 400,000 follicles are still present at puberty. The excess follicles are depleted during the childbearing years, with only 400 follicles ovulated during the reproductive period (Hunter, 2011). The ovarian cycle begins when the follicular cells (ovum and surrounding cells) swell and the maturation process starts. The maturing follicle at this stage is called a graafian follicle. The ovary raises many follicles monthly, but usually only one follicle matures to reach ovulation. The ovarian cycle consists of three phases: the follicular phase, ovulation, and the luteal phase.

FOLLICULAR PHASE

This phase is so named because it is when the follicles in the ovary grow and form a mature egg. This phase starts on day 1 of the menstrual cycle and continues until ovulation, approximately 10

ESSENTIALS of Maternity, Newborn, & Women's Health

Nursing - **THIRD EDITION** Susan Scott Ricci, ARNP, MSN, MEd

to 14 days later. The follicular phase is not consistent in duration because of the time variations in follicular development. These variations account for the differences in menstrual cycle lengths (Hunter, 2011). The hypothalamus is the initiator of this phase. Increasing levels of estrogen secreted from the maturing follicular cells and the continued growth of the dominant follicle cell induce proliferation of the endometrium and myometrium. This thickening of the uterine lining supports an implanted ovum if pregnancy occurs.

Prompted by the hypothalamus, the pituitary gland releases follicle-stimulating hormone (FSH), which stimulates the ovary to produce 5 to 20 immature follicles. Each follicle houses an immature oocyte or egg. The follicle that is targeted to mature fully will soon rupture and expel a mature oocyte in the process of ovulation. A surge in luteinizing hormone (LH) from the anterior pituitary gland is actually responsible for affecting the final development and subsequent rupture of the mature follicle.

OVULATION

At ovulation, a mature follicle ruptures in response to a surge of LH, releasing a mature oocyte (ovum). This usually occurs on day 14 in a 28-day cycle. When ovulation occurs, there is a drop in estrogen. Typically ovulation takes place approximately 10 to 12 hours after the LH peak and 24 to 36 hours after estrogen levels peak (Hunter, 2011). The distal ends of the fallopian tubes become active near the time of ovulation and create currents that help carry the ovum into the uterus. The life span of the ovum is only about 24 hours; unless it meets a sperm on its journey within that time, it will die.

During ovulation, the cervix produces thin, clear, stretchy, slippery mucus that is designed to help the sperm travel up through the cervix to meet the ovum for fertilization. Ovulation symptoms also include vaginal spotting, an increase in vaginal discharge giving the woman a “feeling of wetness,” an increased libido leading to more desire to be intimate, a slight rise in basal body temperature, and lower abdominal cramping.

The one constant, whether a woman's cycle is 28 days or 120 days, is that ovulation takes place 14 days before menstruation (Brown et al., 2011).

Take Note!

Some women can feel a pain on one side of the abdomen around the time the egg is released. This midcycle pain is called mittelschmerz.

LUTEAL PHASE

ESSENTIALS of Maternity, Newborn, & Women's Health

Nursing - **THIRD EDITION** Susan Scott Ricci, **ARNP, MSN, MEd**

The luteal phase begins at ovulation and lasts until the menstrual phase of the next cycle. It typically occurs on days 15 through 28 of a 28-day cycle. After the follicle ruptures as it releases the egg, it closes and forms a corpus luteum. The corpus luteum secretes increasing amounts of the hormone progesterone, which interacts with the endometrium to prepare it for implantation. At the beginning of the luteal phase, progesterone induces the endometrial glands to secrete glycogen, mucus, and other substances. These glands become tortuous and have large lumens due to increased secretory activity. The progesterone secreted by the corpus luteum causes the temperature of the body to rise slightly until the start of the next period. A significant increase in temperature, usually 0.5° to 1°F, is generally seen within a day or two after ovulation has occurred; the temperature remains elevated until 3 days before the onset on the next menstruation (Alderson, 2011). This rise in temperature can be plotted on a graph and gives an indication of when ovulation has occurred. In the absence of fertilization, the corpus luteum begins to degenerate and consequently ovarian hormone levels decrease. As estrogen and progesterone levels decrease, the endometrium undergoes involution. In a 28-day cycle, menstruation then begins approximately 14 days after ovulation in the absence of pregnancy. FSH and LH are generally at their lowest levels during the luteal phase and highest during the follicular phase.

Endometrial Cycle

The endometrial cycle occurs in response to cyclic hormonal changes. The four phases of the endometrial cycle are the proliferative phase, secretory phase, ischemic phase, and menstrual phase.

PROLIFERATIVE PHASE

The proliferative phase starts with enlargement of the endometrial glands in response to increasing amounts of estrogen. The blood vessels become dilated and the endometrium increases in thickness dramatically from 0.5 to 5 mm in height and increases eightfold in thickness in preparation for implantation of the fertilized ovum (Heffner & Schust, 2010). Cervical mucus becomes thin, clear, stretchy, and more alkaline, making it more favorable to sperm to enhance the opportunity for fertilization. The proliferative phase starts on about day 5 of the menstrual cycle and lasts to the time of ovulation. This phase depends on estrogen stimulation resulting from ovarian follicles, and this phase coincides with the follicular phase of the ovarian cycle.

SECRETORY PHASE

The secretory phase begins at ovulation to about 3 days before the next menstrual period. Under the influence of progesterone released by the corpus luteum after ovulation, the endometrium becomes thickened and more vascular (growth of the spiral arteries) and glandular (secretion of more glycogen and lipids). These dramatic changes are all in preparation for implantation, if it were to occur. This phase typically lasts from day 15 (after ovulation) to day 28 and coincides with the luteal phase of the ovarian cycle. In the absence of fertilization by day 23 of the

ESSENTIALS of Maternity, Newborn, & Women's Health

Nursing - **THIRD EDITION** Susan Scott Ricci, ARNP, MSN, MEd

menstrual cycle, the corpus luteum begins to degenerate and consequently ovarian hormone levels decrease. As estrogen and progesterone levels decrease, the endometrium undergoes involution.

ISCHEMIC PHASE

If fertilization does not occur, the ischemic phase begins. Estrogen and progesterone levels drop sharply during this phase as the corpus luteum starts to degenerate. Changes in the endometrium occur with spasm of the arterioles, resulting in ischemia of the basal layer. The ischemia leads to shedding of the endometrium down to the basal layer, and menstrual flow begins.

MENSTRUAL PHASE

The menstrual phase begins as the spiral arteries rupture secondary to ischemia, releasing blood into the uterus, and the sloughing of the endometrial lining begins. If fertilization does not take place, the corpus luteum degenerates. As a result, both estrogen and progesterone levels fall and the thickened endometrial lining sloughs away from the uterine wall and passes out via the vagina. The beginning of the menstrual flow marks the end of one menstrual cycle and the start of a new one. Most women report menstrual bleeding for an average of 3 to 7 days. The amount of menstrual flow varies, but averages 1 ounce or a range of approximately 2/3 to 2 2/3 ounces in volume per cycle (Mattson & Smith, 2011).

Menstrual Cycle Hormones

The menstrual cycle involves a complex interaction of hormones. The predominant hormones include gonadotropin-releasing hormone, FSH, LH, estrogen, progesterone, and prostaglandins. **Box 3.1** summarizes menstrual cycle hormones.

BOX 3.1: SUMMARY OF MENSTRUAL CYCLE HORMONES

- Luteinizing hormone (LH) rises and stimulates the follicle to produce estrogen.
- As estrogen is produced by the follicle, estrogen levels rise, inhibiting the output of LH.
- Ovulation occurs after an LH surge damages the estrogen-producing cells, resulting in a decline in estrogen.
- The LH surge results in establishment of the corpus luteum, which produces estrogen and progesterone.
- Estrogen and progesterone levels rise, suppressing LH output.
- Lack of LH promotes degeneration of the corpus luteum.
- Cessation of the corpus luteum means a decline in estrogen and progesterone output.
- The decline of the ovarian hormones ends their negative effect on the secretion of LH.
- LH is secreted, and the menstrual cycle begins again.

GONADOTROPIN-RELEASING HORMONE

ESSENTIALS of Maternity, Newborn, & Women's Health

Nursing - **THIRD EDITION** Susan Scott Ricci, **ARNP, MSN, MED**

Gonadotropin-releasing hormone (GnRH) is secreted from the hypothalamus in a pulsatile manner throughout the reproductive cycle. It pulsates slowly during the follicular phase and increases during the luteal phase. GnRH induces the release of FSH and LH to assist with ovulation.

FOLLICLE-STIMULATING HORMONE

Follicle-stimulating hormone (FSH) is secreted by the anterior pituitary gland and is primarily responsible for the maturation of the ovarian follicle. FSH secretion is highest and most important during the first week of the follicular phase of the reproductive cycle.

LUTEINIZING HORMONE

Luteinizing hormone (LH) is secreted by the anterior pituitary gland and is required for both the final maturation of preovulatory follicles and luteinization of the ruptured follicle. As a result, estrogen production declines and progesterone secretion continues. Thus, estrogen levels fall a day before ovulation, and progesterone levels begin to rise.

ESTROGEN

Estrogen is secreted by the ovaries and is crucial for the development and maturation of the follicle. Estrogen is predominant at the end of the proliferative phase, directly preceding ovulation. After ovulation, estrogen levels drop sharply as progesterone dominates. In the endometrial cycle, estrogen induces proliferation of the endometrial glands. Estrogen also causes the uterus to increase in size and weight because of increased glycogen, amino acids, electrolytes, and water. Blood supply is expanded as well.

PROGESTERONE

Progesterone is secreted by the corpus luteum. Progesterone levels increase just before ovulation and peak 5 to 7 days after ovulation. During the luteal phase, progesterone induces swelling and increased secretion of the endometrium. This hormone is often called the hormone of pregnancy because of its calming effect (reduces uterine contractions) on the uterus, allowing pregnancy to be maintained.

PROSTAGLANDINS

Prostaglandins are primary mediators of the body's inflammatory processes and are essential for the normal physiologic function of the female reproductive system. They are a closely related group of oxygenated fatty acids that are produced by the endometrium, with a variety of effects throughout the body. Although they have regulatory effects and are sometimes called hormones, prostaglandins are not

ESSENTIALS of Maternity, Newborn, & Women's Health

Nursing - THIRD EDITION Susan Scott Ricci, ARNP, MSN, MEd

technically hormones because they are produced by all tissues rather than by special glands (Stables & Rankin, 2010). Prostaglandins increase during follicular maturation and play a key role in ovulation by freeing the ovum inside the graafian follicle. Large amounts of prostaglandins are found in menstrual blood. Research is ongoing as to the various roles prostaglandins play in the menstrual cycle (Catalano, Wilson, Boddy, & Jabbour, 2011).

Menopausal Transition

Menopausal transition or perimenopause and menopause are biologic markers of the transition from young adulthood to middle age. Neither of these is a symptom or disease, but rather a natural maturing of the reproductive system.

During the perimenopausal years (2 to 8 years prior to menopause), women may experience physical changes associated with decreasing estrogen levels, which may include vasomotor symptoms of hot flashes, irregular menstrual cycles, sleep disruptions, forgetfulness, irritability, mood disturbances, decreased vaginal lubrication, night sweats, fatigue, vaginal atrophy, and depression (Burbos & Morris, 2011). Vasomotor symptoms (hot flashes and night sweats) are the most common complaints for which women seek treatment. Several therapies can be considered to help manage these complaints. Choosing an appropriate treatment approach for the management of these symptoms requires careful assessment of the risk/benefit ratio of each alternative, as well as individual client preference (Thacker, 2011).

Menopause is a universal and irreversible part of the overall aging process involving a woman's reproductive system, after which she no longer menstruates. This naturally occurring phase of every woman's life marks the end of her childbearing capacity. The average age of natural menopause—defined as 1 year without a menstrual period—is 50 to 51 years old (Alexander, LaRosa, Bader, & Garfield, 2010). This period is frequently termed the *climacteric* or *perimenopause*, but mostly recently the *menopausal transition* has been used (Coney, 2011). As the average life expectancy for women increases, the number of women reaching and living in menopause has escalated. Most women can expect to spend more than one third of their lives beyond menopause. It is usually marked by atrophy of the breasts, uterus, fallopian tubes, and ovaries (Coney, 2011).

Many women pass through menopause without untoward symptoms. These women remain active and in good health with little interruption of their daily routines. Other women experience vasomotor symptoms, which give rise to sensations of heat, cold, sweating, headache, insomnia, and irritability (Daley, Stokes-Lampard, & MacArthur, 2011).

Until recently, hormone therapy was the mainstay of menopause pharmacotherapy, but with the recent results of the Women's Health Initiative trial and the Heart and Estrogen Replacement Study (HERS), the use of hormone therapy has become controversial. Many women have turned to nontraditional remedies to manage their menopausal symptoms. Common complementary and alternative medicine (CAM) remedies used for the treatment of menopausal symptoms include black cohosh, dong quai, St John's wort, hops, wild yam, ginseng, evening primrose oil, exercise, and acupuncture. Evidence supporting the efficacy and safety of most CAM for relief of menopausal symptoms is limited and most

ESSENTIALS of Maternity, Newborn, & Women's Health

Nursing - **THIRD EDITION** Susan Scott Ricci, ARNP, MSN, MEd

of the reports of efficacy are largely anecdotal (Shou, Li, & Liu, 2011). Nurses can play a major role in assisting menopausal women by educating and counseling them about the multitude of options available for disease prevention and treatments for menopausal symptoms during this time of change in their lives. Menopause should be an opportunity for women to strive for a healthy, long life, and nurses can help to make this opportunity a reality. (See [Chapter 4](#) for more information about menopause.)

Recall Linda, who was experiencing changes in her menstrual patterns. Which hormones might be changing, and which systems might they affect? What approach should the nurse take to enlighten Linda about what is happening to her?

MALE REPRODUCTIVE ANATOMY AND PHYSIOLOGY

The male reproductive system, like that of the female, consists of those organs that facilitate reproduction. The male organs are specialized to produce and maintain the male sex cells, or sperm; to transport them, along with supporting fluids, to the female reproductive system; and to secrete the male hormone testosterone. The organs of the male reproductive system include the penis, scrotum, two testes (where sperm cells and testosterone are made), and accessory organs (epididymis, vas deferens, seminal vesicles, ejaculatory duct, urethra, bulbourethral glands, and prostate gland).

External Male Reproductive Organs

The penis and the scrotum form the external genitalia in the male ([Fig. 3.7](#)).

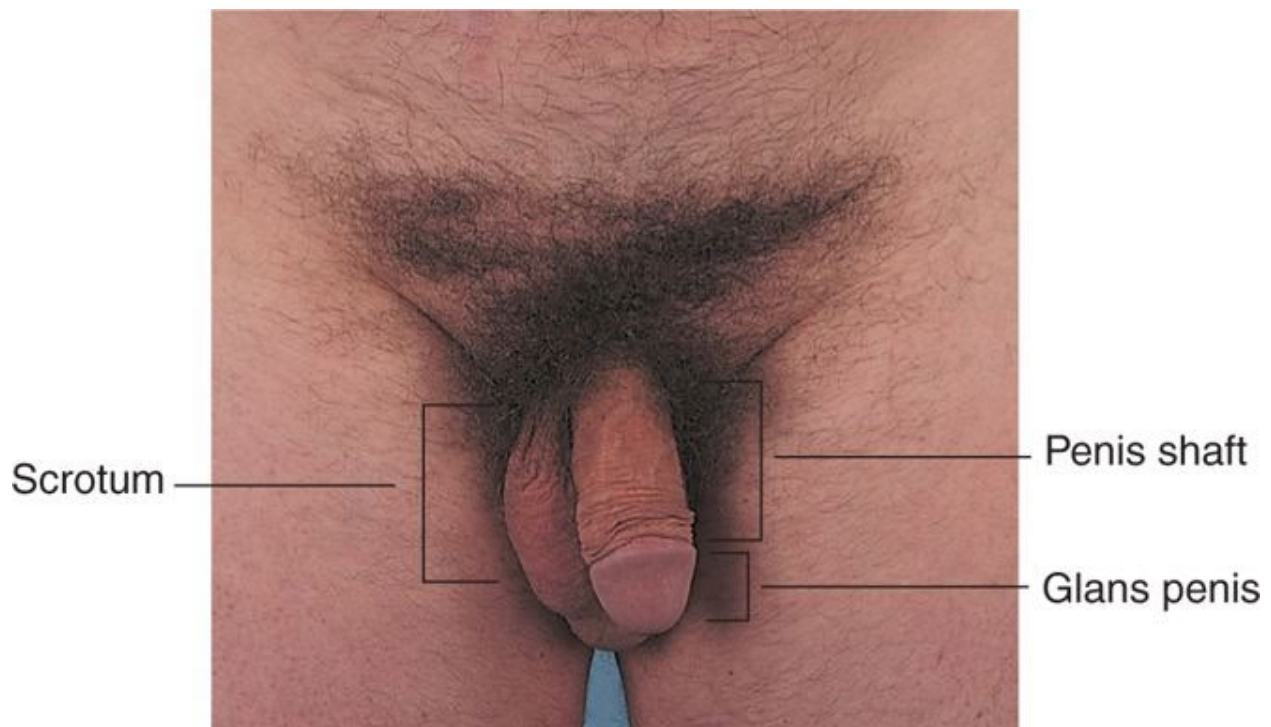

FIGURE 3.7

The external male reproductive organs. (Photo by B. Proud.)

Penis

The **penis** is the organ for copulation and serves as the outlet for both sperm and urine. The skin of the penis is thin, with no hairs. The prepuce (foreskin) is a circular fold of skin that extends over the glans unless it is removed by circumcision shortly after birth. The urinary meatus, located at the tip of the penis, serves as the external opening to the urethra ([Fig. 3.8](#)). The penis is composed mostly of erectile tissue. Most of the body of the penis consists of three cylindrical spaces (sinuses) of erectile tissue. The two larger ones, the corpora cavernosa, are side by side. The third sinus, the corpus spongiosum, surrounds the urethra. Erection results when nerve impulses from the autonomic nervous system dilate the arteries of the penis, allowing arterial blood to flow into the erectile tissues of the organ.



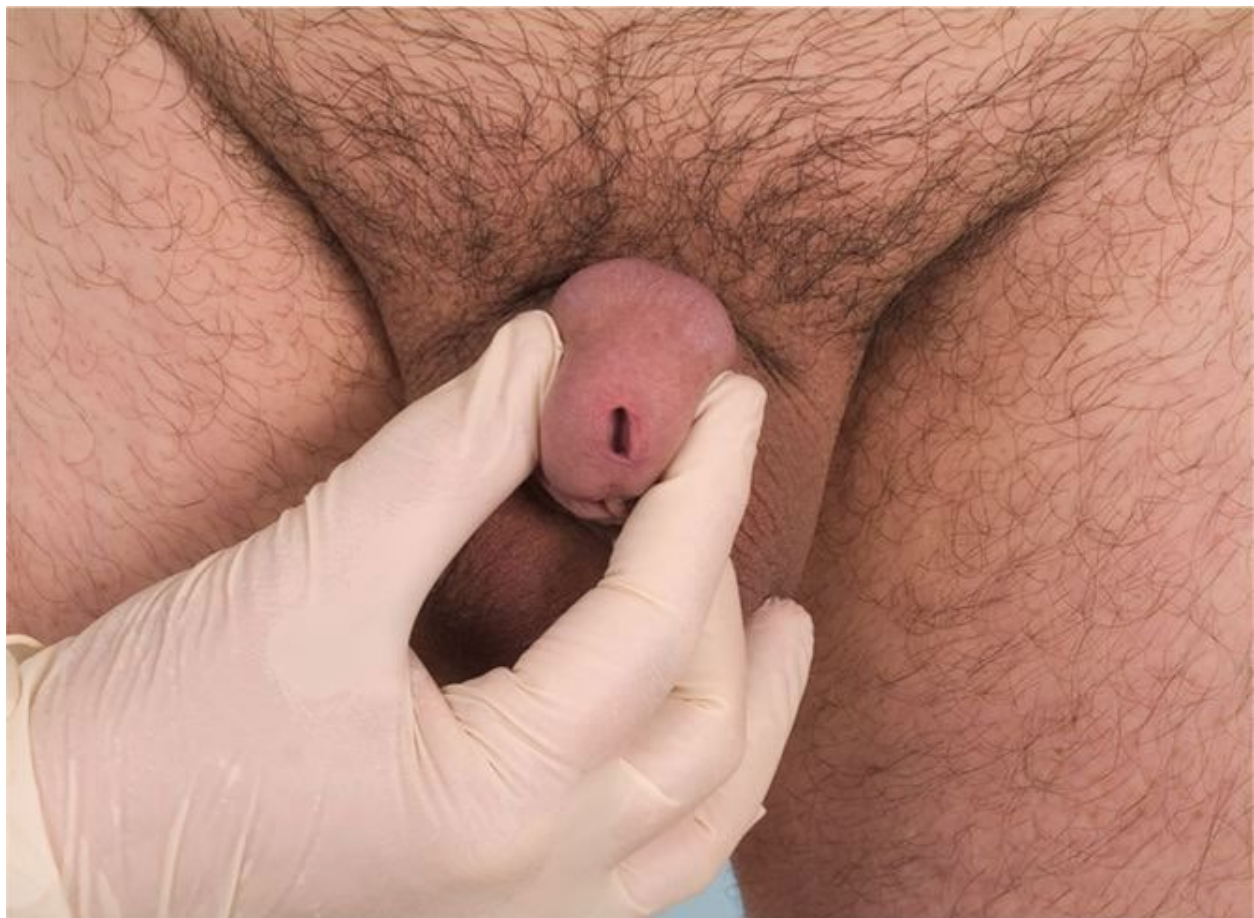

FIGURE 3.8

The urinary meatus. (Photo by B. Proud.)

Scrotum

The scrotum is the thin-skinned sac that surrounds and protects the testes. The scrotum also acts as a climate-control system for the testes, because they need to be slightly cooler than body temperature to allow normal sperm development. The cremaster muscles in the scrotal wall relax or contract to allow the testes to hang farther from the body to cool or to be pulled closer to the body for warmth or protection (Patton et al., 2012). A medial septum divides the scrotum into two chambers, each of which encloses a testis.

Internal Male Reproductive Organs

The internal structures include the testes, the ductal system, and accessory glands ([Fig. 3.9](#)).

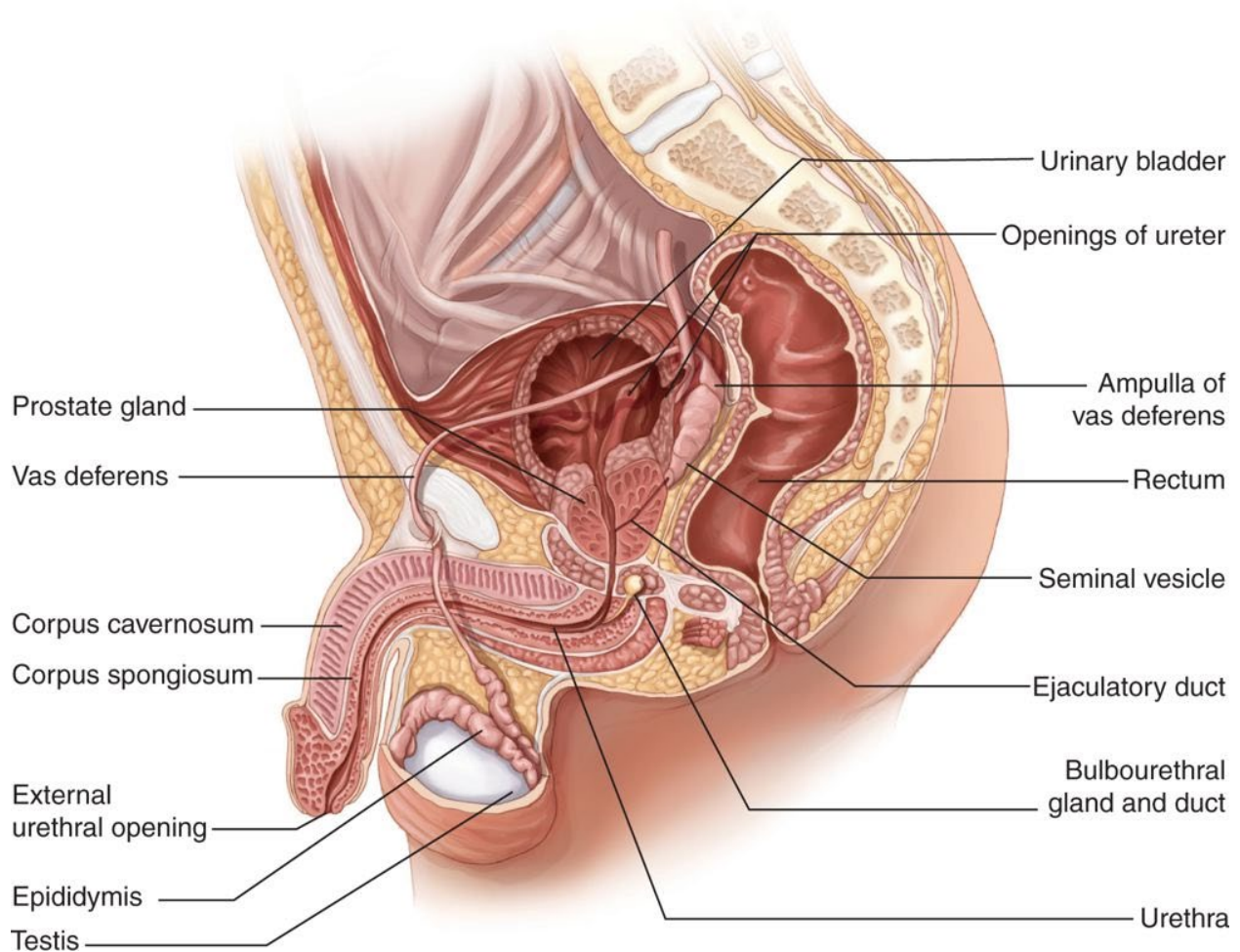

FIGURE 3.9

ESSENTIALS of Maternity, Newborn, & Women's Health

Nursing - **THIRD EDITION** Susan Scott Ricci, **ARNP, MSN, MEd**

Lateral view of the internal male reproductive organs. (Source: Anatomical Chart Company. [2001]. *Atlas of human anatomy*. Springhouse, PA: Springhouse.)

Testes

The **testes** are oval bodies in the size of large olives that lie in the scrotum; usually the left testis hangs a little lower than the right one. The testes have two functions: producing sperm and synthesizing testosterone (the primary male sex hormone). Sperm is produced in the seminiferous tubules of the testes. Similar to the female reproductive system, the anterior pituitary releases the gonadotropins, FSH and LH. These hormones stimulate the testes to produce testosterone, which assists in maintaining spermatogenesis, increases sperm production by the seminiferous tubules, and stimulates production of seminal fluid (Patton et al., 2012). The epididymis, which lies against the testes, is a coiled tube almost 20 feet long. It collects sperm from the testes and provides the space and environment for sperm to mature ([Fig. 3.10](#)).

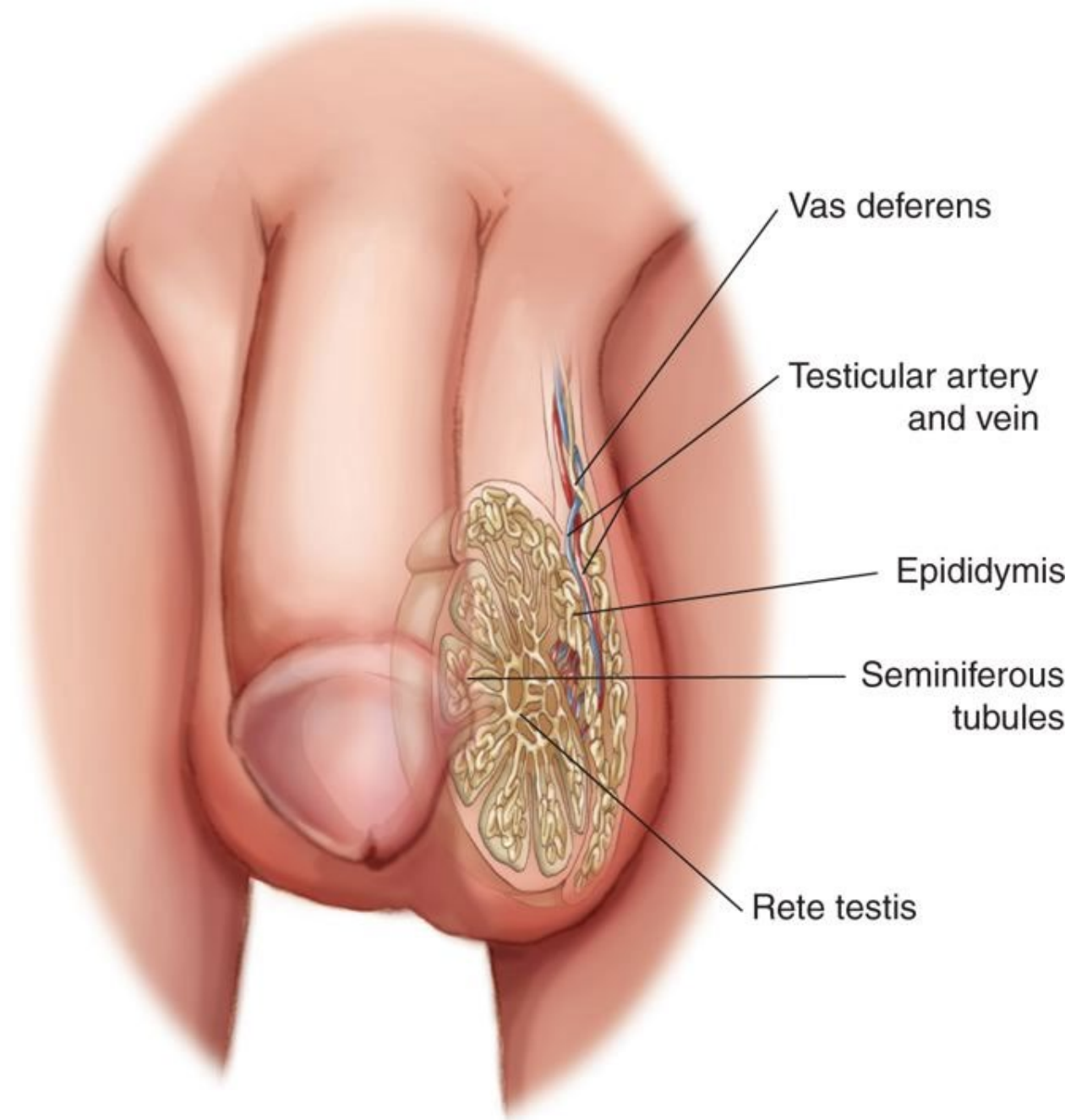

FIGURE 3.10

Internal structures of a testis.

The Ductal System

ESSENTIALS of Maternity, Newborn, & Women's Health

Nursing - THIRD EDITION Susan Scott Ricci, ARNP, MSN, MED

The vas deferens is a cord-like duct that transports sperm from the epididymis. One such duct travels from each testis up to the back of the prostate and enters the urethra to form the ejaculatory ducts. Other structures, such as blood vessels and nerves, also travel along with each vas deferens and together form the spermatic cord. The urethra is the terminal duct of the reproductive and urinary systems, serving as a passageway for semen (fluid containing sperm) and urine. It passes through the prostate gland and the penis and opens to the outside.

Accessory Glands

The seminal vesicles, which produce nutrient seminal fluid, and the prostate gland, which produces alkaline prostatic fluid, are both connected to the ejaculatory duct leading into the urethra. The paired seminal vesicles are convoluted pouch-like structures lying posterior to, and at the base of, the urinary bladder in front of the rectum. They secrete an alkaline fluid that contains fructose and prostaglandins. The fructose supplies energy to the sperm on its journey to meet the ovum, and the prostaglandins assist in sperm mobility.

The prostate gland lies just under the bladder in the pelvis and surrounds the middle portion of the urethra. Usually the size of a walnut, this gland enlarges with age. The prostate and the seminal vesicles above it produce fluid that nourishes the sperm. This fluid provides most of the volume of semen, the secretion in which sperm are expelled during ejaculation. Other fluid that makes up the semen comes from the vas deferens and from mucous glands in the head of the penis.

The bulbourethral glands (Cowper's glands) are two small structures about the size of peas, located inferior to the prostate gland. They are composed of several tubes whose epithelial linings secrete a mucus-like fluid. It is released in response to sexual stimulation and lubricates the head of the penis in preparation for sexual intercourse. Their existence is said to be constant, but they gradually diminish in size with advancing age.

Male Sexual Response

Regardless of the type of sexual stimulation, the physiologic response in both men and women is similar and usually follows a four-phase pattern:

- *Excitement:* The person experiences sexual arousal with specific changes such as the erection of the penis in males.
- *Plateau:* Physiologic changes of the excitement phase level off.
- *Orgasm:* The tension that built up during the previous two phases is released.
- *Resolution:* The body returns to the physiologic nonstimulated state (Golanty & Edlin, 2012).

Sexual behavior involves the participation of autonomic and somatic nerves and the integration of numerous spinal sites in the central nervous system (CNS). The penile portion of the process that leads to erections represents only a single component. Penile erections are an integration of complex physiologic processes involving the CNS, peripheral nervous system, and hormonal and vascular systems (Kim, 2011). With sexual stimulation, the arteries leading to the penis dilate

ESSENTIALS of Maternity, Newborn, & Women's Health

Nursing - **THIRD EDITION** Susan Scott Ricci, ARNP, MSN, MEd

and increase blood flow into erectile tissues. At the same time, the erectile tissue compresses the veins of the penis, reducing blood flow away from the penis. Blood accumulates, causing the penis to swell and elongate and producing an erection. As in women, the culmination of sexual stimulation is an orgasm, a pleasurable feeling of physiologic and psychological release.

Orgasm is accompanied by emission (movement of sperm from the testes and fluids from the accessory glands) into the urethra, where the sperm and fluids are mixed to form semen. As the urethra fills with semen, the base of the erect penis contracts, which increases pressure. This pressure forces the semen through the urethra to the outside (ejaculation). During ejaculation, the ducts of the testes, epididymis, and vas deferens contract and cause expulsion of sperm into the urethra, where the sperm mixes with the seminal and prostatic fluids. These substances, together with mucus secreted by accessory glands, form the semen, which is discharged from the urethra.

KEY CONCEPTS

- The female reproductive system produces the female reproductive cells (the eggs, or ova) and contains an organ (uterus) where the fetus develops. The male reproductive system produces the male reproductive cells (the sperm) and contains an organ (penis) that deposits the sperm within the female.
- The internal female reproductive organs consist of the vagina, the uterus, the fallopian tubes, and the ovaries. The external female reproductive organs make up the vulva. These include the mons pubis, the labia majora and minora, the clitoris and prepuce, structures within the vestibule, and the perineum.
- The breasts are accessory organs of the female reproductive system that are specialized to secrete milk following pregnancy.
- The main function of the reproductive cycle is to stimulate growth of a follicle to release an egg and prepare a site for implantation if fertilization occurs.
- Menstruation, the monthly shedding of the uterine lining, marks the beginning and end of the cycle if fertilization does not occur.
- The ovarian cycle is the series of events associated with a developing oocyte (ovum or egg) within the ovaries.
- At ovulation, a mature follicle ruptures in response to a surge of luteinizing hormone (LH), releasing a mature oocyte (ovum).
- The endometrial cycle is divided into four phases: the follicular or proliferative phase, the luteal or secretory phase, the ischemic phase, and the menstrual phase.
- The menstrual cycle involves a complex interaction of hormones. The predominant hormones are gonadotropin-releasing hormone (GnRH), follicle-stimulating hormone (FSH), LH, estrogen, progesterone, and prostaglandins.
- The organs of the male reproductive system include the penis, scrotum, two testes (where sperm cells and testosterone are made), and accessory organs (epididymis, vas deferens, seminal vesicles, ejaculatory ducts, urethra, bulbourethral glands, and prostate gland).